



Fungal Diseases in Immunocompetent and Immunocompromised Hosts

John E. Bennett, MD
Bethesda, MD

7/25/2026



Disclosures of Financial Relationships with Relevant Commercial Interests

- None

What We Are Going To Do

- I give key characteristics, you name mycosis
- Leave treatment to Dr. Alexander
- Skim over the top



Must Know Fungal Facts #1 Understand Dimorphism

- Fungus looks like yeast in tissue or smear, grows like mold (dimorphic)

- Blastomycosis
- Histoplasmosis
- Coccidioidomycosis
- Paracoccidioidomycosis
- Sporotrichosis
- Talaromycosis

- Looks like a yeast, grows like a yeast

- Cryptococcosis
- Trichosporonosis
- Candidiasis (pseudohyphae in tissue except glabrata)

- Looks like a mold, grows like a mold

- Aspergillosis
- Mucormycosis
- Fusariosis
- Scedosporiosis



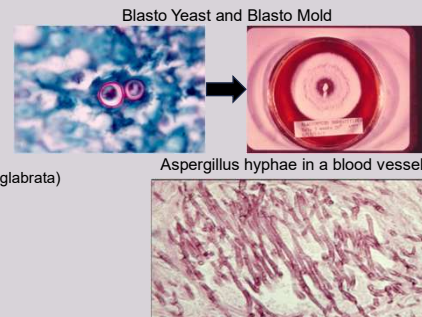

Must Know Fungal Facts

#2 Location, Location, Location! (Major Areas For Infection)

- West of the Mississippi, Mexico: Coccidioidomycosis
- Southeast Asia, South China: Talaromycosis (Penicilliosis)
- Mississippi and Ohio River valleys: Blastomycosis
- South America: Paracoccidioidomycosis



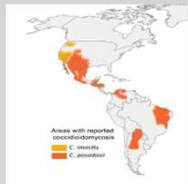

Coccidioidomycosis



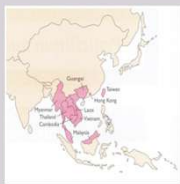

Talaromycosis



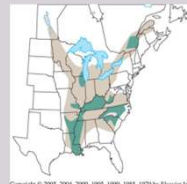

Blastomycosis



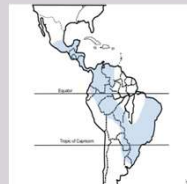

Paracoccidioidomycosis

Question #1

What mycosis has these key characteristics?

- Yeast in tissue, mold in culture
- Predispose: Anti-TNF drugs, HIV, corticosteroids
- Can have pancytopenia, abnormal LFT, miliary lung infiltrates
- Addison's disease, blood culture negative endocarditis
- Urine, serum antigen useful
- Acute pneumonia case clusters exposed to soil with bird or bat guano

- Cryptococcus
- Histoplasmosis
- Coccidioidomycosis
- Blastomycosis

Question #1

What mycosis has these key characteristics?

- Yeast in tissue, mold in culture
- Predispose: Anti-TNF drugs, HIV, corticosteroids
- Can have pancytopenia, abnormal LFT, miliary lung infiltrates
- Addison's disease, blood culture negative endocarditis
- Urine, serum antigen useful
- Acute pneumonia case clusters exposed to soil with bird or bat guano

- Cryptococcus
- Histoplasmosis***
- Coccidioidomycosis
- Blastomycosis

Histoplasmosis

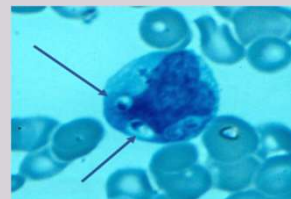

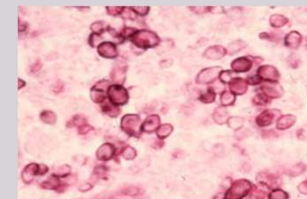

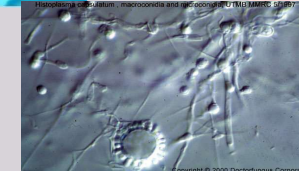

Gingival Ulcer

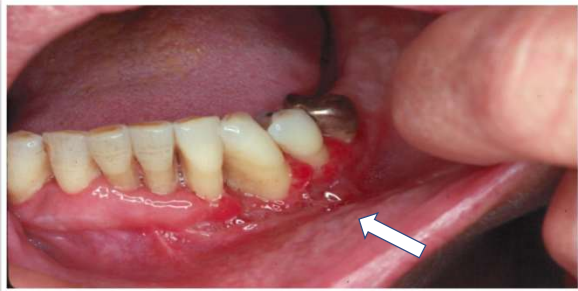

1/4 Cases have oral lesion in disseminated histoplasmosis

Tongue and Penile Lesions Mucosal Lesions Can Resemble Squamous Carcinoma



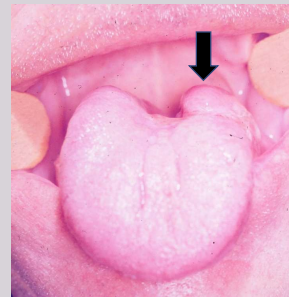

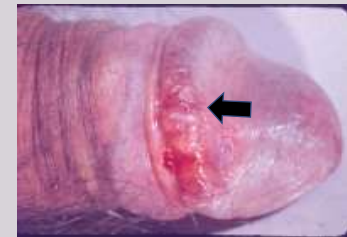

Miliary Lung Lesion in Disseminated Histoplasmosis (Looks Like PJP on Imaging)



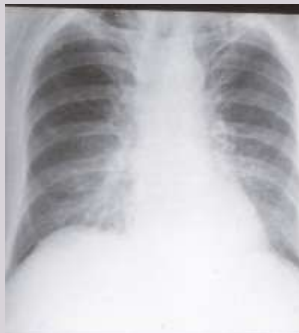

Question #2

What mycosis is this?

- Chronic meningitis: headache, altered mental state
- Predispose: HIV, corticosteroids
- Serum, CSF antigen useful
- Yeast in body and in culture

- A. Cryptococcus
- B. Histoplasmosis
- C. Coccidioidomycosis
- D. Blastomycosis
- E. Paracoccidioidomycosis

Question #2

What mycosis is this?

- Chronic meningitis: headache, altered mental state
- Predispose: HIV, corticosteroids
- Serum, CSF antigen useful
- Yeast in body and in culture

A. *Cryptococcus**

- B. Histoplasmosis
- C. Coccidioidomycosis
- D. Blastomycosis
- E. Paracoccidioidomycosis

Cryptococcosis



- *Cryptococcus neoformans* species complex:
 - Worldwide, pigeon guano, corticosteroids, transplants, HIV, ICL
- *Cryptococcus gattii* species complex
 - Pacific coast, Australia, tropics, trees, often previously healthy
 - Serum antibody to GM-CSF
- Chronic lymphocytic meningitis
 - Headache, confusion, cranial nerve palsies, +/- fever, vision loss
 - Relieve high opening pressure (LP's, shunt)
 - HIV ARV-naïve: consider delay ARV (IRIS)
 - Skin lesions (10%) like molluscum contagiosum
- Lung: Serum antigen can be negative if just lung
- Cryptococcal antigen in CSF, serum
 - screening blood of HIV+ with low CD4

- Cryptococcal lung lesions usually asymptomatic
- Skin lesions can resemble molluscum contagiosum
- Mucicarmine often stains crypto pink



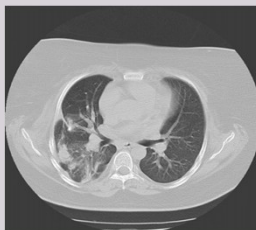

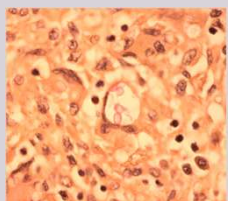

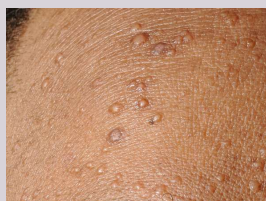

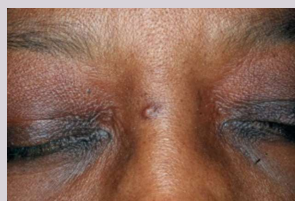

Question #3

What mycosis is this?

- Broad based budding yeast, grows as mold
- Previously healthy with lung portal but skin lesions in 70%
- A few case clusters around waterways
- USA: Mississippi and Ohio River valleys

- A. *Cryptococcus*
- B. Histoplasmosis
- C. Coccidioidomycosis
- D. Blastomycosis
- E. Paracoccidioidomycosis

Question #3

What mycosis is this?

- Broad based budding yeast, grows as mold
- Previously healthy with lung portal but skin lesions in 70%
- A few case clusters around waterways
- USA: Mississippi and Ohio River valleys

- A. Cryptococcus
- B. Histoplasmosis
- C. Coccidioidomycosis
- D. Blastomycosis***
- E. Paracoccidioidomycosis

Blastomyces dermatitidis, B. gilchristii

- Yeast with broad based bud, thick wall
- Acute pneumonia may self heal
- Indolent, progressive pneumonia
- Disseminates to skin, bone, male GU track
- Histo antigen often positive



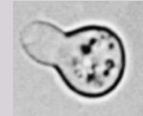

Blastomycosis



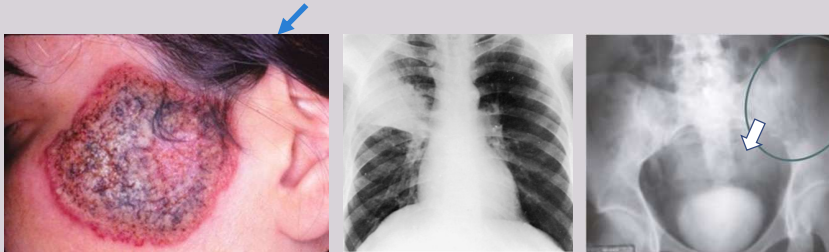

Question #4

What mycosis is this?

- Dust exposure
- West of Mississippi, Mexico
- Round in tissue, mold in culture

- A. Cryptococcus
- B. Histoplasmosis
- C. Coccidioidomycosis
- D. Blastomycosis
- E. Paracoccidioidomycosis

Question #4

What mycosis is this?

- Dust exposure
- West of Mississippi, Mexico
- Round in tissue, mold in culture

- A. Cryptococcus
- B. Histoplasmosis
- C. **Coccidioidomycosis***
- D. Blastomycosis
- E. Paracoccidioidomycosis

Coccidioidomycosis = Valley Fever

- Two species, one disease: *C. immitis* and *C. posadasii*
 - Both serious lab hazards
 - Southwest USA; Washington state
- Acute pneumonia 2 weeks after inhalation: arthralgias or erythema nodosum may accompany. Resolves.
- Residual nodule or thin-walled cavity may persist
- Dissemination: African Americans, HIV, SOT, TNF inhibitors
- Bone, skin, chronic meningitis
- **Eosinophils in blood and CSF**

Coccidioidomycosis
Solitary Pulmonary Cavity



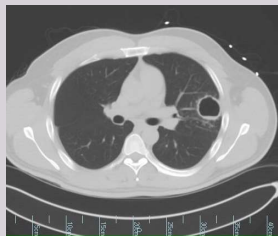

Disseminated Disease:
Skin



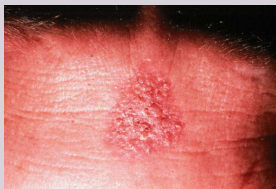

Bone



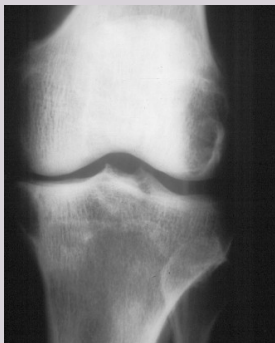

Question #5

What mycosis is this?

- Worked on a farm years ago in Brazil, Columbia, Venezuela, Ecuador
- Mouth or nose lesion, asymptomatic lung lesion
- Multi-budding yeast on biopsy, mold on culture

- A. Cryptococcus
- B. Histoplasmosis
- C. **Coccidioidomycosis**
- D. Blastomycosis
- E. Paracoccidioidomycosis

Question #5

What mycosis is this?

- Worked on a farm years ago in Brazil, Columbia, Venezuela, Ecuador
- Mouth or nose lesion, asymptomatic lung lesion
- Multi-budding yeast on biopsy, mold on culture

- A. Cryptococcus
- B. Histoplasmosis
- C. Coccidioidomycosis
- D. Blastomycosis
- E. **Paracoccidioidomycosis***

Paracoccidioidomycosis

- Rural Central and South America
- Several Species
- Starts in lung, disseminates
- May appear decades after leaving endemic area
- Multiple Buds



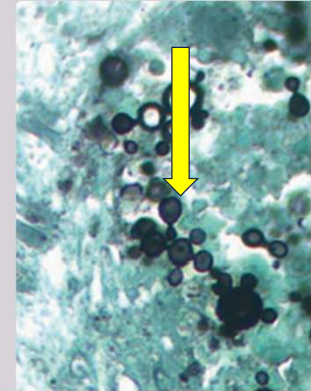

Question #6

What mycosis is this?

- Grows as a mold in the body and in culture
- Multiple painful red skin lesions in half
- Routine blood cultures grow a septated mold in a third to a half
- Very, very immunosuppressed patients

- A. Scedosporiosis
- B. Lomentosporiosis
- C. Mucormycosis
- D. Fusariosis
- E. Alternariosis

Question #6

What mycosis is this?

- Grows as a mold in the body and in culture
- Multiple painful red skin lesions in half
- Routine blood cultures grow a septated mold in a third to a half
- Very, very immunosuppressed patients

- A. Scedosporiosis
- B. Lomentosporiosis
- C. Mucormycosis
- D. **Fusariosis***
- E. Alternariosis

Fusariosis

Typical skin lesions with varying degrees of central necrosis



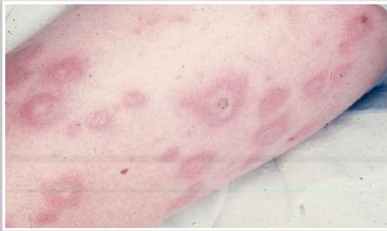

Fusariosis

- Severely immunocompromised patients
- Mold, looks like Aspergillus in tissue
- Red, tender skin nodules
- Routine blood culture grows mold in a third to half the patients

Question #7

What mycosis is this?

- Immunosuppressed:
 - Prolonged severe neutropenia
 - Stem cell and solid organ transplants
 - Chronic granulomatous disease
 - Inhaled spores into lung or paranasal sinus
 - Septate hyphae
 - Halo sign or crescent sign on CT, ecthyma gangrenosa
- A. Scedosporiosis
B. Aspergillosis
C. Mucormycosis
D. Lomentosporiosis

Question #7

What mycosis is this?

- Immunosuppressed:
 - Prolonged severe neutropenia
 - Stem cell and solid organ transplants
 - Chronic granulomatous disease
 - Inhaled spores into lung or paranasal sinus
 - Septate hyphae
 - Halo sign or crescent sign on CT, ecthyma gangrenosa
- A. Scedosporiosis
B. Aspergillosis*
C. Mucormycosis
D. Lomentosporiosis

Aspergillosis

Halo Sign



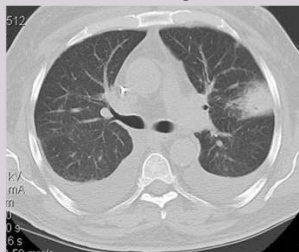

Crescent Sign



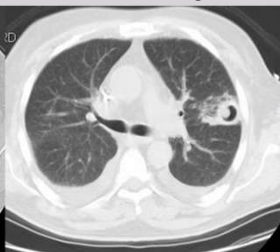

Ecthyma



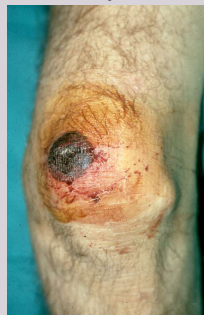

Question #8

What mycosis is this?

- Mold in tissue, mold in culture. Wide, pauciseptate hyphae
- Sinusitis in poorly controlled diabetics
- Pneumonia, dissemination in immunosuppressed

- A. Scedosporiosis
- B. Aspergillosis
- C. Fusariosis
- D. Mucormycosis

Question #8

What mycosis is this?

- Mold in tissue, mold in culture. Wide, pauciseptate hyphae
- Sinusitis in poorly controlled diabetics
- Pneumonia, dissemination in immunosuppressed

- A. Scedosporiosis
- B. Aspergillosis
- C. Fusariosis
- D. Mucormycosis***

Mucormycosis

- Infection acquired by inhaling spores into lung or paranasal sinus
- Rhizopus, Rhizomucor, Mucor, Cunninghamella, Apophysomyces, Saksenaia
- Broad, flexible non-septate hyphae, right angle branching
- Rhino-orbital: poorly controlled Diabetes mellitus or immunosuppression
- Pulmonary: neutropenia, immunosuppression



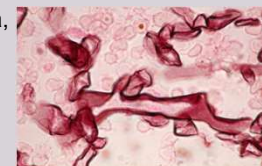

Mucormycosis

Cavity After PMN Return



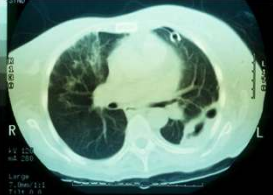

Ethmoid Sinus Infection



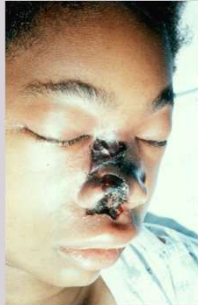

Halo Sign in a Leukemic



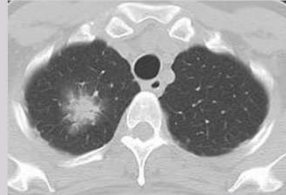

Question #9

What mycosis is this?

- Southeast Asia, Southern China, Taiwan
- Yeast in tissue, mold in culture
- Papular skin lesions
- Majority of cases PLWH

- A. Lomentosporiosis
- B. Scedosporiosis
- C. Talaromycosis
- D. Paracoccidioidomycosis
- E. Pythiosis

Question #9

What mycosis is this?

- Southeast Asia, Southern China, Taiwan
- Yeast in tissue, mold in culture
- Papular skin lesions
- Majority of cases PLWH

- A. Lomentosporiosis
- B. Scedosporiosis
- C. **Talaromycosis***
- D. Paracoccidioidomycosis
- E. Pythiosis

Talaromycosis



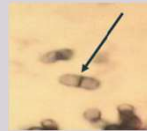

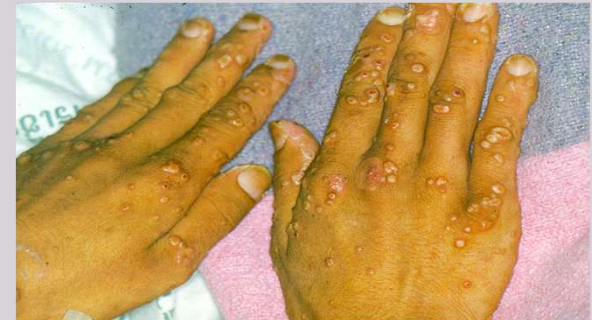

Question #10

What are these lesions in a febrile, recently neutropenic patient?

- A. Babesia microti
- B. Candida tropicalis
- C. Fusarium oxysporum
- D. Aspergillus flavus
- E. Streptococcus anginosus



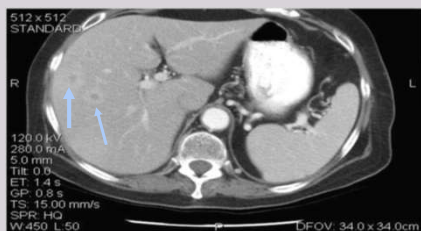

Question #10

What are these lesions in a febrile, recently neutropenic patient?

- A. Babesia microti
- B. Candida tropicalis***
- C. Fusarium oxysporum
- D. Aspergillus flavus
- E. Streptococcus anginosus

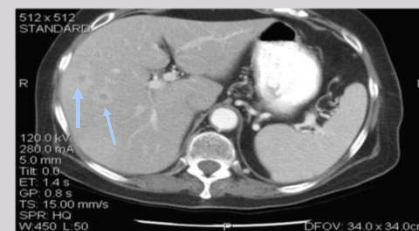

Candidiasis

- Fundoscopy for retinal lesions in candidemia patients
 - Intravitreal Rx may be needed
- Remove intravenous catheter with candidemia
- *Candida auris* hospital outbreaks. Spreads on hands, surfaces
 - Screening for high-risk hospital admissions
- Fluconazole resistance in *C. auris*, *C. krusei* (*Pichia kudriavzevii*)
 - *C. glabrata* (*Nakaseomyces glabratus*)
- Fungitell (1-3) beta-D-glucan positive in serum, CSF



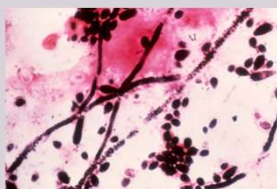

Candida endophthalmitis:
“fluff balls” floating in the vitreous humor



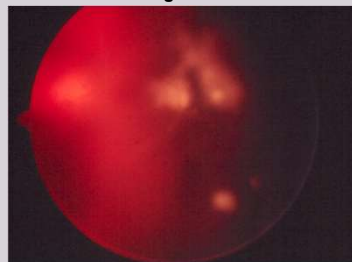

Candida Lesions in a Neutropenic Patient



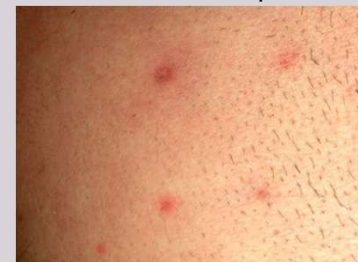

Sporotrichosis

- *Sporothrix schenckii*, (*brasiliensis*, *globosa*, *pallida*, *mexicana*)
- Lives on plants, inoculated by minor trauma
- Brazil and surrounding countries: >10,000 cases from infected cats
- Lymphangitic spread
- RARE: lung, disseminated
- Similar lesions: *mycobacterium marinum*, *nocardia brasiliensis*



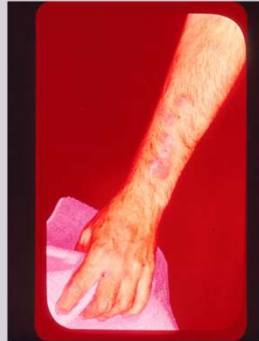

Mycetoma (Madura Foot)

- Minor trauma to foot or hand
- Firm swelling progresses over years
- Draining sinuses
- Grains in pus
- Fungi or higher bacteria



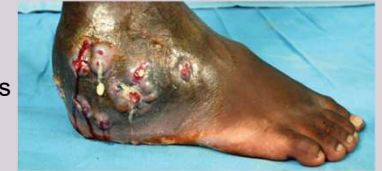

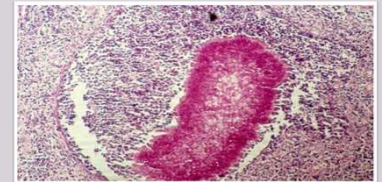

Mycoses Worth Mentioning

- *Scedosporium apiospermum*: immunosuppressed host clinically resembling aspergillosis. Brain abscess after near **drowning** in polluted water. **Amphotericin b-resistant**
- *Trichosporonosis*: like candidiasis but **echinocandin resistant**

If They Tell You This...Think This

- Capsule: cryptococcus
- Broad based bud: blastomycosis
- Septated mold: aspergillus, fusariosis, scedosporiosis
- Aseptate wide mold: mucormycosis
- Yeast on a blood smear: histoplasmosis
- Mold growing in routine blood culture: fusariosis

That's It!
It's all perfectly clear, isn't it?

